The Effect of Topical Interferon Alpha-2b in Refractory Limbal Vernal Keratoconjunctivitis: A Case Report

Mitra Akbari^{1*}

^{1*}Associate Professor of Ophthalmology, Corneaand Anterior Segment Fellowship, Eye Research Center, Eye Department, School of Medicine, Guilan University of Medical Sciences, Rasht, Iran. E-mail: mitra.akbari20@gmail.com

ABSTRACT

 $\label{eq:purpose:Reporting our results on the management of a steroid-resistant limbal vernal keratoconjunctivitis (VKC) by topical interferon alpha-2b (IFN-$\pi2b$) eye drops.$

Methods: Case report.

Results: A 20-year-old man was admitted to our cornea clinic with the chief complaints of itching and photophobia in eyes and foreign body sensation, redness, and ptosis in a both eyes. He had a 10-year history of gradually enlarging limbal gelatinous masses on both eyes, which according to the other signs and impression cytology (IC)was diagnosed as a VKC. As the disease in his left eye was more severe and persistent with maximum topical steroid usage, we started the topical IFN- \propto 2beye drops, thata rapid therapeutic response was observed. Afterthree months of using the topical IFN- \propto 2b all ocular surface inflammation and other symptoms rapidly disappeared and we continued this drug till another 3 months, at 12-months follow-up, there was no recurrence of the limbal papillary hypertrophic lesions and other symptoms and signs of VKC.

Conclusion: In a refractory VKC, topical IFN- \propto 2b can be used and enhance remission in such complex cases and can resolve patient's complains rapidly.

KEYWORDS

Vernal Keratoconjunctivitis, Interferon Alpha-2b, Steroid Resistant Vernal Keratoconjunctivitis.

Introduction

Vernal keratoconjunctivitis (VKC) is a seasonal bilateral chronic allergic inflammatory ocular disorder, which is mostly observed in low-aged cases and in areas with mild temperature and dry weather.Pruritus, photophobia, tearing, and mucoid depletion may be seen in cases with VKC. Also, clinical presentations such as superior tarsal and limbal papillae, conjunctival hyperemia, and corneal involvement in the form of punctate epithelial keratitis, macroerosions, shield ulcers, plaque formation, and corneal neovascularization are reported in these patients. [1].

The major medication for the treatment of anterior segment inflammation is the use of corticosteroids and the topical use of these drugs is still one of the main therapy methods for inflammation, but undesirable ocular complications including glaucoma and cataract usually inhibit the chronic use of them.Cyclosporine A and tacrolimus, which have calcineurin inhibiting effect, are now widely used as "steroid-sparing" topical drugs for the prevention and treatment of diseases with T-cell-mediated pathophysiology and most cornea and ocular surface disorders [2-6]. To avoid steroid-related complications, and in resistance cases, immunomodulator drugs including topical cyclosporine A and tacrolimus have recently been used for the treatment of VKC, tacrolimus is a drug that suppresses the immune system and has many applications in the ocular surface and corneal chronic inflammations. [3, 7-10].

In a recalcitrant case of VKC, use of other immunosuppressant may be the optimal method.Interferons are a group of natural proteins that act as immunomodulatory agents. Tacrolimus in multiple studies and interferon alpha-2b (IFN alpha-2b) in a few studies have been successfully used for treatment of such cases [11]. In one comparative study 2immunomodulatory agents, tacrolimus and IFN- \propto 2b compared in the treatment of VKC that had an equal effect in that's therapeutic effects.[12]In the present case report, a case of recalcitrant limbal VKC that properly managed with topical IFN- \propto 2b eye drops was studied.

Case Report

The patient was a 20 years-old man with a complaint of reduced vision, ocular burning, and photophobia in both eyes since 10 years ago that referred to our cornea clinic. His complains was aggravated since last 2 years. The past medical history was unremarkable. He was under medical treatment by topical steroids for a long time, but his complains aggravated despite these medications. On slit-lamp biomicroscopy, bilateral limbal papillary hypertrophic

and nodular lesions were seen. (Figure 1).

The differential diagnosis of limbal nodules may have many categories of allergic, inflammatory, infectious, and neoplastic diseases [13]. Our approach for confirming the diagnosis was obtaining impression cytology (IC). Impression cytology specimens were taken from both cornea and tarsal conjunctiva. Some goblet cells and many eosinophils could be seen on IC. According to this finding of IC, the diagnosis was the vernal keratoconjunctivitis with a hypertrophic limbal papillary reaction. The presence of some goblet cells in IC represented to some degree of stem cell damage in this case. Results were recorded using digital corneal photography (Imagenet; Topcon SL-8Z, Tokyo, Japan) during follow-up period. All risks and benefits were clearly explained, and informed consent was obtained from the patient.

The patient had a history of long-time treatment with topical antihistamines, mast cell stabilizers, and steroids that had not a marked improvement. This allergic inflammatory reaction was resistant to steroid therapy that previously prescribed and we used for another 2 weeks without any improvement in his conditions. We used the IFN- \propto 2b eye drops every 6 hours that continued for 6 months. After 3 months treatment, all signs and symptoms were reduced and the limbal papillary hypertrophy were regressed and maintained until 12 months follow-up time.

In this study, 1,000,000 IU/mL IFN alpha-2b ophthalmic preparationswere used for topical treatment. It was prepared with a dilution of 3,000,000 IU/mL IFN alpha- 2b solution (3 MIU/cc PDferon-B; Pooyesh Daru Co, Iran) in artificial tears (Tear lose; Sinu Daru Co, Iran). It should be stored in 2–8°C.

Discussion

Clinical forms of vernal keratoconjunctivitis include palpebral, limbal and mixed. The palpebral form is specified by polygonal, flat-topped, giant cobblestone papillae of the superior tarsal conjunctiva. The limbal form is less usual and specified by a broad, thickened, opacification of the superior limbus. The tissue is formed of lymphocytes, plasma cells, macrophages, basophils, and a great number of eosinophils. The specific Horner-Trantas dots are white dots of eosinophils and epithelial debris. Corneal disorders can be seen in 50% of patients that range from punctuate epithelial keratitis to superficial pannus to corneal shield ulcers. Ten percent of cases show signs of corneal ulcers. The clinical diagnosis of VKC is performed considering the records of the patient and ocular examination. Conjunctival scrapings and exhibiting eosinophils can help acknowledge, however, they are not necessarily required for diagnosis. The enlarged size of papillae and the long time bulbar form of inflammation demonstrate a less favorable prognosis and induce further complications such as limbal stem cell deficiency (LSCD).[14, 15]

Contrary to its name, VKC disease can be regularly observed in all seasons. Although this disease was reported to be not singly IgE-mediated, its pathogenesis is multifactorial, mediated by Th2 lymphocytes, eosinophils, IgE, mast cells, and a complex network of interleukins and cell mediators. In most cases, the clinical course of VKC is self-limiting and may disappear following puberty. Some long standing limbal VKC patients will face sight-threatening complications, which are mainly due to corneal involvement andLSCD [1, 15, 16]like our patient who had some goblet cells in the impressioncytology that represented as partially LSCD.

For the therapy of VKC, various drugs have been prescribed such as antihistamines, mast-cell stabilizers, and nonsteroidal anti-inflammatory medications. The major therapeutic method is the use of topical steroids for moderate to severe cases of VKC; but some patients can still be seen with symptoms, in spite of therapy with topical steroids. Chronic consumption of steroids can be related to several side effects including glaucoma, cataract, and secondary infections. In order to elude these side effects in refractory cases, immunomodulator drugs such as topical cyclosporine A,tacrolimus and IFN alpha- 2b have formerly been consumed. [11, 17].

Topical tacrolimus 0.05% can be helpfulin decreasing the use of corticosteroids and is an efficient alternative for the treatment of resistant VKC, with lower complications.[14]In our case that was resistant to topical steroids, we used the topical IFN alpha- 2b ophthalmic eye drops that well tolerated and rapidly subsided the inflammation and shrinkagesthe limbalpapillary hypertrophy.

IFN alpha-2b is a type of IFN considered to be an immunomodulatory cytokine. The efficacy of topical IFN drops in the therapy of ocular disorders such as pterygium has been evaluated.[17, 18].

Recently, Turan-Vural et alshowed good efficiency and safety of short-term therapy with IFN alpha-2b in treatment of resistant VKC. The result of this study is compatible to our result. In this study although most of the favorable effects achieved were during the 2-month therapy with IFN alpha-2b, they were sustained after thecessation of therapy until 6 months. They concluded that the use of IFN alpha-2b could be considered as a promising treatment for short-term therapy[11].In another comparative study 2 immunomodulatory agents, tacrolimus and IFN- \propto 2b compared in the treatment of VKC that had an equal effect in that's therapeutic effects [12].

In our patient, the limbal lesion was due to an allergic inflammatory process that was diagnosed according to clinical presentations and IC. The limbal inflammation in limbal VKC should be controlled as soon as possible especially in steroid resistant cases that IFN alpha-2b is the one of proper toll in these situations. In our case, papillary hypertrophic lesions completely healed after 3-months of topical IFN- \propto 2btreatment. Ultimately the cornea was clear without any conjunctivalization. We observed that the topicalIFN- \propto 2bis so effective in the steroid-resistant VKC and efficient in alleviating signs and symptoms of severe VKC that was refractory to topical steroid treatment. This indicated that IFN- \propto 2b is more available and cheaper than topical tacrolimus in the treatment of recalcitrant VKC.

In conclusion, in a refractory VKC, topical IFN-∝2bcan be used to enhance remission in such complex cases and canresolvepatient's complains rapidly.

Consent

Written informed consent was obtained from the patient before the preparation of this case report.

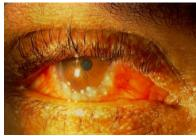

Figure 1. Sever limbal papillary hypertrophy before treatment with interferon alpha-2b eye drops

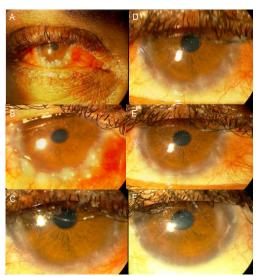

Figure 2. Limbal papillary hypertrophy shrinkage after treatment with topical interferon alpha-2b eye drops, (A) at a baseline, (B) 7 days, (C) 14 days, (D) 28 days, (E) 2 months, and (F) 3 months after treatment

References

- Sangwan, V.S., Jain, V., Vemuganti, G.K., & Murthy, S.I. (2011). Vernal keratoconjunctivitis with limbal stem cell deficiency. *Cornea*, 30(5), 491-496.https://doi.org/10.1097/ico.0b013e3181cbf9d3
- [2] Ghasemi, H., & Djalilian, A. (2019). Topical calcineurin inhibitors: expanding indications for corneal and ocular surface inflammation. *Journal of ophthalmic & vision research*, 14(4), 398-399. https://doi.org/10.18502/jovr.v14i4.5435
- [3] Akbari, M., Moghadam, R.S., Elmi, R., Nosrati, A., Taghiabadi, E., & Aghdami, N. (2019). Topical tacrolimus as an adjunct to conventional therapy for stromal herpetic keratitis: A randomized clinical trial. *Journal of ophthalmic & vision research*, 14(4), 400-411. https://doi.org/10.18502/jovr.v14i4.5437
- [4] Haddadi, S., Shahrokhirad, R., Ansar, M.M., Marzban, S., Akbari, M., & Parvizi, A. (2018). Efficacy of preoperative administration of acetaminophen and melatonin on retrobulbar block associated pain in cataract surgery. *Anesthesiology and pain medicine*, 8(5), e61041. https://doi.org/10.5812/aapm.61041
- [5] Takzare, A., Sadrossadat, H., Sanatkar, M., Roustaie, S., &Goudarzi, M. (2019). Effect of ondansetron on post-anesthesia delirium in sevoflurane anesthetized children undergoing eye surgery in Farabi hospital in 2015. *International Journal of Pharmaceutical Research*, 11(1), 1781-1785.
- [6] Khosravi, M. (2020). Eating disorders among patients with borderline personality disorder: understanding the prevalence and psychopathology. *Journal of Eating Disorders*, 8(1), 1-9.
- [7] Akpek, E.K., Dart, J.K., Watson, S., Christen, W., Dursun, D., Yoo, S., & Gottsch, J.D. (2004). A randomized trial of topical cyclosporin 0.05% in topical steroid-resistant atopic keratoconjunctivitis. *Ophthalmology*, 111(3), 476-482. https://doi.org/10.1016/j.ophtha.2003.05.035
- [8] Chatterjee, A., Bandyopadhyay, S., & Bandyopadhyay, S.K. (2019). Efficacy, Safety and Steroid-sparing Effect of Topical Cyclosporine A 0.05% for Vernal Keratoconjunctivitis in Indian Children. *Journal of* ophthalmic & vision research, 14(4), 412-418. https://doi.org/10.18502/jovr.v14i4.5439
- [9] Takzare, N., Hosseini, M.J., Bakhtiarian, A., Takzare, A., & Habibi, P. (2008). The teratogenic effects of flurazepam intake during organogenesis of the rat fetus. *Toxicology mechanisms and methods*, 18(9), 711-716.
- [10] Espahbodi, E., Takzare, A., Sanatkar, M., & Goudarzi, M. (2019). Comparison of effectiveness and safety of labetalol and hydralazine on blood pressure during cataract surgery in patients with hypertension. *Revista Latinoamericana de Hipertension*, 14(4), 301-304.
- [11] Turan-Vural, E., Acar, B.T., & Acar, S. (2012). The efficacy of topical interferon alpha 2b treatment in refractory vernal keratoconjunctivitis. *Ocular immunology and inflammation*, 20(2), 125-129.https://doi.org/10.3109/09273948.2012.656877
- Zanjani, H., Aminifard, M.N., Ghafourian, A., Pourazizi, M., Maleki, A., Arish, M., & Jalali, F.B. (2017).
 Comparative evaluation of tacrolimus versus interferon alpha-2b eye drops in the treatment of vernal keratoconjunctivitis: a randomized, double-masked study. *Cornea*, *36*(6), 675-678. https://doi.org/10.1097/ico.00000000001200
- [13] Akbari, M., & Elmi, R. (2017). Herpes simplex virus and human papillomavirus coinfections in hyperimmunoglobulin E syndrome presenting as a conjunctival mass lesion. *Case reports in medicine*, 2017. https://doi.org/10.1155/2017/1650841
- [14] Kheirkhah, A., Zavareh, M.K., Farzbod, F., Mahbod, M., & Behrouz, M.J. (2011). Topical 0.005% tacrolimus eye drop for refractory vernal keratoconjunctivitis. *Eye*, 25(7), 872-880. https://doi.org/10.1038/eye.2011.75
- [15] Baradaran-Rafii, A., Akbari, M., Shirzadeh, E., & Shams, M. (2015). Single block conjunctival limbal autograft for unilateral total limbal stem cell deficiency. *Journal of ophthalmic & vision research*, 10(1), 90-92.
- [16] Khosravi, M., Mirbahaadin, M., & Kasaeiyan, R. (2020). Understanding the influence of high noveltyseeking on academic burnout: Moderating effect of physical activity. *European Journal of Translational*

Myology, *30*(2).

- [17] Mackensen, F., Max, R., & Becker, M.D. (2006). Interferon therapy for ocular disease. Current opinion in ophthalmology, 17(6), 567-573.https://doi.org/10.1097/ICU.0b013e328010ab35
- [18] Esquenazi, S. (2005). Treatment of early pterygium recurrence with topical administration of interferon alpha-2b. *Canadian journal of ophthalmology*, 40(2), 185-187. https://doi.org/10.1016/s0008-4182(05)80031-6