

Glaucoma Management in an Early Adulthood Axenfeld-Rieger Syndrome: A Case Report

Ririn Nislawati¹, Fachria Jumiah^{1,2}, Ratih Natasha^{1,2}, Noro Waspodo², Andi Tenrisanna Devi²

¹Ophthalmology Department, Medical Faculty, Hasanuddin University, Makassar, Indonesia

²Hasanuddin University Hospital, Makassar, Indonesia

Corresponding Author email: ririn_ji@yahoo.com

ABSTRACT

Glaucoma, the consequence of Axenfeld–Rieger syndrome (ARS) can develop in 50% of patients. It can cause complete permanent blindness if not given appropriate management. A twenty-one-year-old woman came to the clinic with blurred vision in both eyes since the last 3 years, pain in both eyes and headache since the last 2 years and previously medicated. Visual acuity (VA) was 1/60 in both eyes and intraocular pressures (IOP) were 46 mmHg and 37 mmHg respectively. The right eye (RE) showed prominent Schwalbe's line, posterior embryotoxon, corectopia, pseudopolyopia, and diffuse iris stromal hypoplasia. The left eye (LE) showed iris hypoplasia. Gonioscopy revealed iris adhesions in both eyes. Size of cup to disc ratio (CDR) was 0.7 with peripapillary atrophy and myopic crescent in the LE. Humphrey Visual Field (HVF) showed an arcuate defect superiorly, multiple defects in inferior quadrant of the RE and superior arcuate, nasal step in the LE. Non-ocular abnormalities consisted of configuration craniofacial dysmorphism hypertelorism, telecanthus, mid-facial hypoplasia, paraumbilical skin tags, microdontia, hypoplasia, and partial anodontia. We planned trabeculectomy with 5-fluorouracil for both eyes (BE). It has been done in LE. LE uncorrected visual acuity becomes 5/60 and the IOP reduce to 9 mmHg in the 14th day of surgery. Glaucoma in Axenfeld–Rieger syndrome could be treated by trabeculectomy with 5FU.

Keywords: Axenfeld-Rieger Syndrome, glaucoma, trabeculectomy, 5-fluorouracil

INTRODUCTION

Axenfeld–Rieger syndrome (ARS) was first describe by an ophthalmologist, Theodor Axenfeld from German in 1934. In 1924, Reiger, another ophthalmologist, described the similar case with addition on disorder of the iris. Axenfeld-Rieger syndrome has a small incidence in worldwide, 1:200,000, so it makes this disease become a very rare autosomal dominant (AD) disorder. The disorders of this syndrome consist of spectrum that showed not only in ocular but also including: craniofacial, dental, and periumbilical abnormalities (Agarwal et al., 2019). There are three groups of Axenfeld-Rieger Disorders, which are: Axenfeld anomaly for patients with posterior embryotoxon and peripheral anterior adhesions, Rieger anomaly for patients with ocular phenotypes including peripheral, anterior adhesions, iris hypoplasia, polyopia, corectopia, and posterior embryotoxon, and Rieger Syndrome patients with Rieger anomaly and systemic malfunctions. For that reason, these groups seem overlapping even with the same gene mutations, which is why the Axenfeld-Rieger group of disorders is called Axenfeld-Rieger Syndrome (ARS) (Seifi & Walter, 2018)

The ARS patients have a lifetime risk of developing glaucoma due to the anomalies in the iridocorneal angle and drainage structures of the eye. It seems that the severity of anomalies not correlated with the age of patients. It was reported that 50% ARS patients with difference onset of age will develop glaucoma. The appropriate guidelines to follow up such case is still unclear (Souzeau et al., 2017) Here, we report a case of a 21-year-old Indonesian woman diagnosed with ARS.

CASES

A twenty-one-year-old women referred to our clinic with suspect ARS and ocular hypertension that already received topical and systemic glaucoma medications for one month. She complained of blurred vision in her both eyes since the last 3 years, pain in BE and headache since the last 2 years also protrusion of eyes since the last 1 year. There were no history of family or siblings with the same condition. Uncorrected visual acuity was 1/60 in BE, IOP 46 mmHg in the RE and 37 mmHg in the LE. Slit lamp biomicroscope of the eye revealed prominent Schwalbe's line, posterior embryotoxon, corectopia, pseudopolyopia and diffuse iris stromal hypoplasia in the RE while iris hypoplasia and pupil unround on the LE (Figure 1). Gonioscopy revealed multiple iris adhesions in the RE and iris adhesion in nasal and inferior quadrants also Schwalbe's line in superior and temporal quadrants in LE (Figure 2).

Figure 1. RE the anterior eye segment on the right eye showed prominent Schwalbe's line, posterior embryotoxon (blue arrow), corectopia (white arrow), pseudopolyopia (black arrow) and diffuse iris stromal hypoplasia (red arrow). LE the anterior eye segment on the left eye showed iris hypoplasia (green arrow) and pupil unround (yellow arrow).

Figure 2. RE gonioscopy revealed on the right eye showed multiple iris adhesions (white arrow). LE Gonioscopy revealed on the left eye showed iris adhesions in quadrants nasal and

inferior (white arrow), Schwalbe's line in quadrants superior and temporal (red arrow).

Humphrey Visual Field (HVF) test showed a superior arcuate and multiple defect in inferior quadrants of the RE. It also showed superior arcuate and nasal step in the LE (Figure 3). Cup Disc Ratio was 0.7 with peripapillary atrophy and myopic crescent in the LE. (Figure 4). It was difficult to evaluate CDR in the RE due to the pupil condition in this eye.

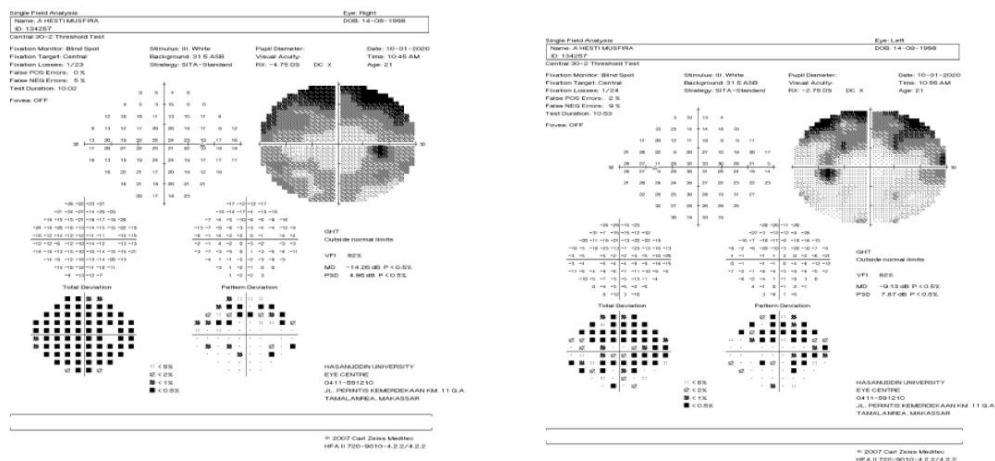

Figure 3. HVF, central 30-2 threshold test showed outside normal limits and general reduction in both eyes

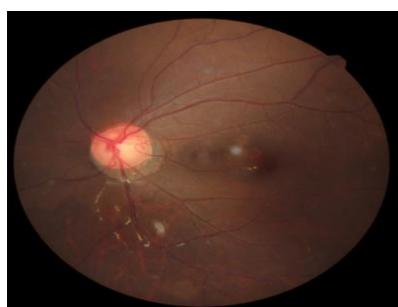

Figure 4. Funduscopy examination showed CDR 0,7 with peripapillary atrophy and myopic crescent in the LE.

Non-ocular abnormalities consisted of a configuration craniofacial dysmorphism hypertelorism, telecanthus, mid-facial hypoplasia and there were partial anodontia besides microdontia and hypodontia and paraumbilical skin tags (Figure 5).

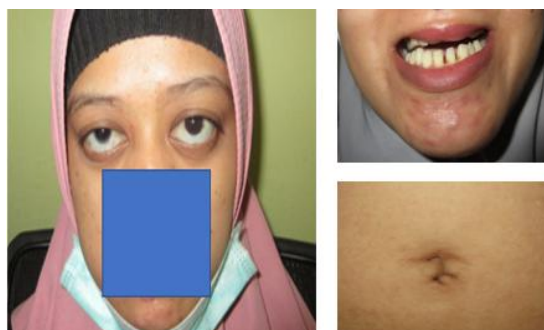

Figure 5. The systemic traits of the reported patient. Craniofacial dysmorphism: hypertelorism, telecanthus, mid-facial hypoplasia and microdontia, hypodontia, partial

anodontia and paraumbilical skin tags

We diagnosed the patients as ARS with secondary glaucoma based on the findings. Even after with added other medical therapy, both intraocular pressures (RE: 45 mmHg and LE: 37 mmHg) were uncontrolled with maximum medical pharmacologic therapy so- we decided to do trabeculectomy in both eyes, with the LE first. A fornix-based trabeculectomy was done with 5-FU (50 mg/ml) on sponge soaked applied between the sclera and the conjunctival flap for five minutes. After removing the sponge, the eye was copiously irrigated with Ringer Lactate to remove any residual 5-FU before we do the next step of trabeculectomy. The triangular scleral flap was reapproximated to its bed with 10.0 nylon and conjunctiva closed in a single layer running suture of 8-0 polyglactin. Topical antibiotic, homatropine and povidone iodine were given topically before we ended the surgery.

Systemic glaucoma medication and topical glaucoma medications for the LE were stopped after the surgery. Topical corticosteroid administered intensively (8 times daily) initially and tapered every week. Topical antibiotic and cycloplegic agent (homatropine) were used for 3 weeks. Topical glaucoma medication continued for the fellow eye. Frequent office visits were planned in the first postoperative month (1st day, 3rd day, 1st week).

The first day examinations after trabeculectomy in the LE showed IOP 5 mmHg, uncorrected visual acuity (UCVA) 5/60, normal anterior chamber depth, with a bleb evaluation (Indiana bleb score): medium height, horizontal extent > 4 hours, moderate vascularity and negative leakage on seidel test (Figure 6). The examination in second weeks postoperatively showed IOP 9 mmHg, UCVA 5/60, normal anterior chamber depth with bleb evaluations: medium height, horizontal extent > 2 -4 hours, mild vascularity, seidel leakage negative. We did not find any early complications such as: wound leaks, hypotony, shallow or flat anterior chamber and serous or hemorrhagic choroidal effusions after the surgery.

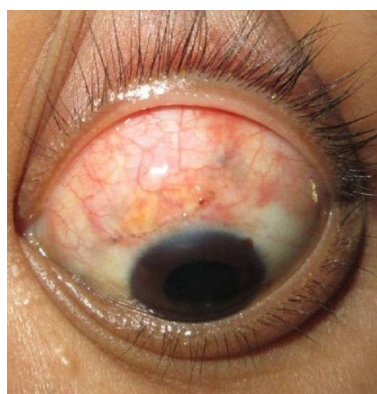

Figure 6. The first day after trabeculectomy with bleb evaluation: medium height, horizontal extent > 4 hours, moderate vascularity, seidel leakage negative.

A B-scan ultrasound for axial length examination on BE was performed after trabeculectomy on LE. It was resulted 26 mm on RE (this eye has not been done any surgery) and 24 mm on LE (already had trabeculectomy) (Figure 7). Unfortunately, we did not perform B-scan ultrasound before the surgery for the LE because the technical problem with the B-scan on that day.

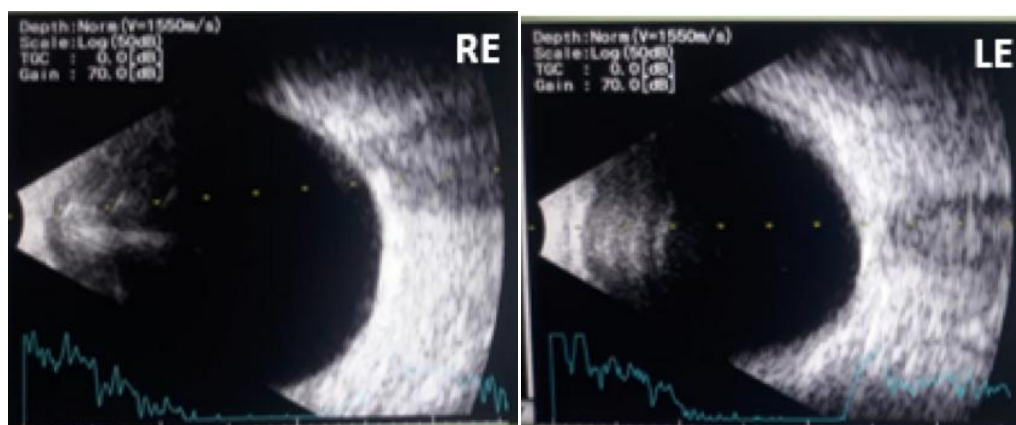

Figure 7. RE B-scan showing an axial length of 26 mm before surgery. LE B-scan showing an

DISCUSSION

Axienfeld-Rieger syndrome is the syndrome that comes from anterior segment dysgenesis of neural crest that characterized by the alteration in the peripheral cornea, iris, and anterior chamber angle, where other ocular and systemic features is not necessarily occurred. (Rao et al., 2018)

It is usually bilateral, asymmetric or even rarely unilateral. This is associated with iris hypoplasia, which is the condition of underdeveloped iris tissue. There was iris hypoplasia, corectopia, and polycoria in this patient. Hypoplasia is an underdeveloped iris tissue condition. Corectopia refers to the displacement of the pupil. The pupil position deviated from its normal pupil, central position and is likely to be associated with high myopia or ectopia lentis. Progressive ectopia can be associated with the Axienfeld-Rieger spectrum as well as iridocorneal endothelial (ICE) syndrome.

Polycoria is a rare condition characterized by full-thickness tears through the changes of the iris that happened to patients with ARS, with the range of being subtle to being profound. In some cases, this condition is related to the location of the pupil, corectopia, and polycoria that can produce abnormal intolerance to visual perception of light (photophobia) and cosmetic tissue. This situation may also lead to anterior displacement of Schwalbe's line, which cause abnormality of the cornea to posterior embryotoxon as the dominant trait and as the key factor in ARS diagnosis, where patients with this condition have no cornea abnormalities such as cornea opacity, sclerocornea or megalocornea (Seifi & Walter, 2018)

Glaucoma can be the cause of blindness to these patients within several years of time. The blockage of Schlemm canal, due to anterior displacement of Schwalbe's line, leads to the increasing of intraocular pressure. It triggers physical changes at the optic nerve head. The compression of optic nerve axonal at the lamina cribrosa, the blockage of the axoplasmic flow, and interference in retrograde neurotrophin transport to RGCs leads to retinal ganglion cells (RGCs) death and blindness if it is left untreated (Seifi & Walter, 2018).

The angle of ARS patients' eye can be obtained open angle or closed angle, as in the research souzeau et al suggested that if one of a family member is diagnosed with PCG and five family members are diagnosed with POAG. This may indicates that genetic architecture is the contribution that come from FOXC and PITX2 (Souzeau et al., 2017). Song et al reported that Gonioscopy suggested iridocorneal adhesion from the anterior angle of the right eye

quadrant in the patient's eye. One of our limitations was that we did not carry out examination on other family members.

There have been 56 cases of ARS seen for more than 10 years with the total 17 eyes from 11 cases (M=2, F=9), with unclassified ADS identified among them. All cases are known to be developmental or Glaucoma with juvenile open angle glaucoma, while one was diagnosed as primary angle glaucoma closure outside reported by Rao et al (2018) Gonioscopy in this patient revealed iris adhesions in the RE. The LE revealed iris adhesions in quadrants nasal and inferior, Schwalbe's line in quadrants superior and temporal. iris adhesions work to connect iris and the anterior angle, which can also be concluded that there are three phenotypes that relate more with PITX2 mutations, such as craniofacial dysmorphism, dental malformation, and umbilical defects. There are also several features that are seen conducted with dental malformation including hypodontia, adentia, or peg-shaped teeth, such as hypertelorism, telechantus, flat nasal bridge, mid facial hypoplasia, shortening of the maxilla and mandible (Chrystal & Walter, 2019).

Topical treatment was unsuccessfully brought IOP to normal in our patient. There are two essential ways of performing the surgery, those are classic trabeculectomy (with or without 5-FU) or filtration surgery with glaucoma shunt implantation, which means that trabeculectomy is performed because of the lack of natural iris. This may be the indication why several surgeons still prefer to perform trabeculectomy for better results.

Left eye UCVA increased from 1/60 pre op to 5/60 on the first day after trabeculectomy + 5-FU. There are some reasonable explanations that can be found in some circumstances such as the age of the patients and how the optic nerves are able to sustain the blood flow with elevated IOP, longer than ones on elderly patients. Swanson and colleagues have proposed that retinal ganglion cells may undergo a period of reversible dysfunction preceding apoptosis (Muhsen, 2018) the maintenance of the same BCVA of 20/30 one year after the surgery and other trial also stated that some patients are stable for more than 6 months without any additional topical therapy (Kozomara et al., 2015)

The increase in IOP also affects the size of the axial length and patients with myopia. Axial elongation associated increase in glaucoma prevalence as 28.1% in a medium to highly myopic study population (Jonas et al., 2017). The vision improvement of this patient could be because the axial length (AL) of the left eye is nearing normal (24 mm). The AL of fellow eye that have not been operated was 26 mm. Trabeculectomy typically yields lower postoperative IOPs and a greater reduction in AL (Pakravan et al., 2017). We cannot conclude this reasoning due to lack of documentation of axial length of LE before surgery, there was no equipment available on that day.

Laser procedures as the options of managing ARS relate to glaucoma are not very useful unless we want to use it to relieve iatrogenic pupillary block or for cyclo-destruction in refractory cases. Strungaru H.M., Irina Diru, Walter M. A, elaborate that glaucoma in ARS patients do not respond perfectly on conventional therapies in gaining lower IOP, which also comes to the result that ARS patients with glaucoma need surgical intervention. (Chrystal & Walter, 2019).

In many cases, trabeculectomy is more preferable in some congenital diseases. More efficient surgical procedure for glaucoma treatment when combined with careful post-surgical care, which is also known as trabeculectomy with 5-FU. (Lindemann et al., 2017) Trabeculectomy is known to have more advantages in treating secondary glaucoma because some rare genetic diseases that affect the eyes and it can give no or little complications post operativity and

with good result.

The effectiveness of trabeculectomy to control the IOP in long term depends on bleb. Bleb failure can happen because of the scarring from any level: conjunctivae, tenon, episcleral, scleral flap and internal ostium. Trabeculectomy augmented with antimetabolites/ anti proliferative agents such as Mitomycin C or 5-fluorouracil may be used in failed angle surgeries. Antimetabolite are used during the procedure in order to reduce bleb failure by minimize and delaying scar tissue formation, enhancing filtration and maintaining the functional bleb. The follow up of patients is needed because the probability of complications, such as: blebitis, endophthalmitis, cataract, avascular filtering blebs, thinning of conjunctiva, hypotony, anterior chamber reaction and endothelial toxicity if mitomycin-C enters into the eye (Radhakrishnan et al., 2014)

CONCLUSION

Glaucoma develops in 50% of ARS cases. In our patient's, there were significant increased visual acuity. LE UCVA was 5/60 post-surgery, before surgery it was 1/60. The IOP decreased on the first day of surgery and persisted until the 14th day of surgery. There were no early postoperative complications. It showed that trabeculectomy with antiproliferative agents like 5-fluorouracil and careful post-surgical care is an efficient surgical procedure for glaucoma treatment in ARS.

REFERENCES

1. Agarwal, P., Jain, K., Sandesh, S., & Chopra, S. (2019). Axenfeld–Rieger Syndrome: Rare Case Presentation and Overview. *Journal of Maxillofacial and Oral Surgery*, 1-62.
2. Seifi, M., & Walter, M. A. (2018). Axenfeld-Rieger syndrome. *Clinical Genetics*, 93(6), 1123-1130.3.
3. Souzeau, E., Siggs, O. M., Zhou, T., Galanopoulos, A., Hodson, T., Taranath, D., ... & Elder, J. E. (2017). Glaucoma spectrum and age-related prevalence of individuals with FOXC1 and PITX2 variants. *European Journal of Human Genetics*, 25(7), 839-847.
4. Rao, A., Padhy, D., Sarangi, S., & Das, G. (2018). Unclassified Axenfeld-Rieger Syndrome: a case series and review of literature. In *Seminars in ophthalmology* (Vol. 33, No. 3, pp. 300-307). Taylor & Francis.
5. Song, W., & Hu, X. (2017). The rare Axenfeld–Rieger syndrome with systemic anomalies: A case report and brief review of literature. *Medicine*, 96(33).
6. Chrystal, P. W., & Walter, M. A. (2019). Aniridia and Axenfeld-Rieger Syndrome: Clinical presentations, molecular genetics and current/emerging therapies. *Experimental Eye Research*, 189, 107815.
7. Muhsen, S. (2018). Severe visual loss and recovery post trabeculectomy-A case report. *American journal of ophthalmology case reports*, 10, 91-95.
8. Kozomara, B., Lazic, R., Potkonjak, E., Bohac, M., & Gabric, N. (2015). Simultaneous Bilateral Implantation of Ex-Press Glaucoma Shunt for Secondary Glaucoma Treatment Due to Axenfeld-Rieger Syndrome: A Case Report. *Adv Ophthalmol Vis Syst*, 3(2), 00081.
9. Jonas, J. B., Weber, P., Nagaoka, N., & Ohno-Matsui, K. (2017). Glaucoma in high myopia and parapapillary delta zone. *PLoS One*, 12(4), e0175120.
10. Pakravan, M., Alvani, A., Esfandiari, H., Ghahari, E., & Yaseri, M. (2017). Post-trabeculectomy ocular biometric changes. *Clinical and Experimental Optometry*, 100(2), 128-132.10.

11. Lindemann, F., Plange, N., Kuerten, D., Schimitzek, H., & Koutsonas, A. (2017). Three-year follow-up of trabeculectomy with 5-fluorouracil. *Ophthalmic research*, 58(2), 74-80.
12. Radhakrishnan, O. K., Pahuja, K., Patel, K., & Chandna, S. (2014). OLOGEN® implant in the management of glaucoma in an unusual case of Axenfeld–Rieger Syndrome. *Oman journal of ophthalmology*, 7(2), 90.